



FIGURE 46e-22 Severe periodontal disease, missing tooth, very mobile teeth.



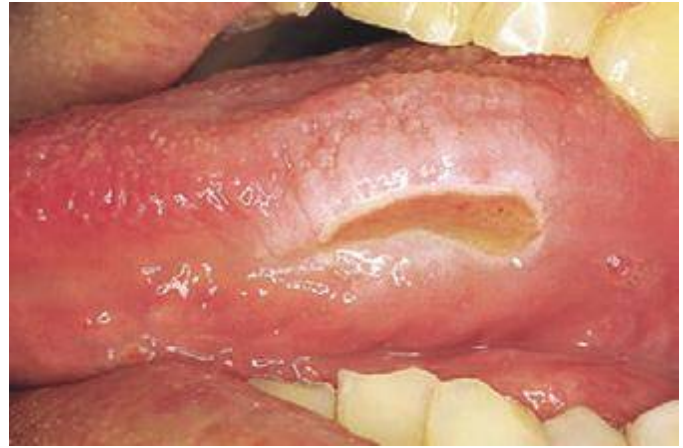

FIGURE 46e-25 Traumatic ulcer.



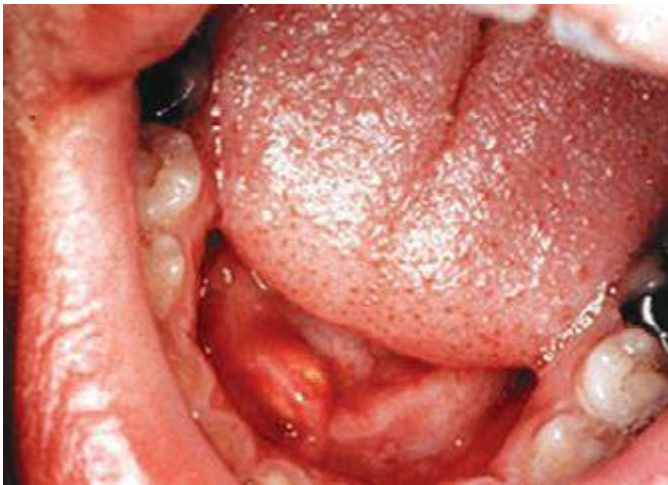

FIGURE 46e-23 Salivary stone.



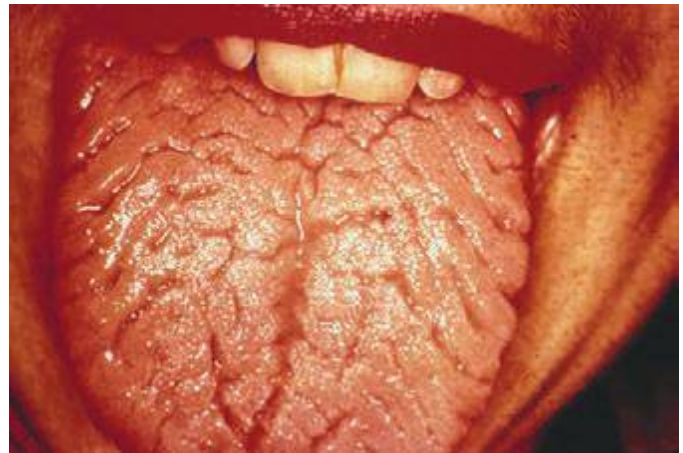

FIGURE 46e-26 Fissured tongue.



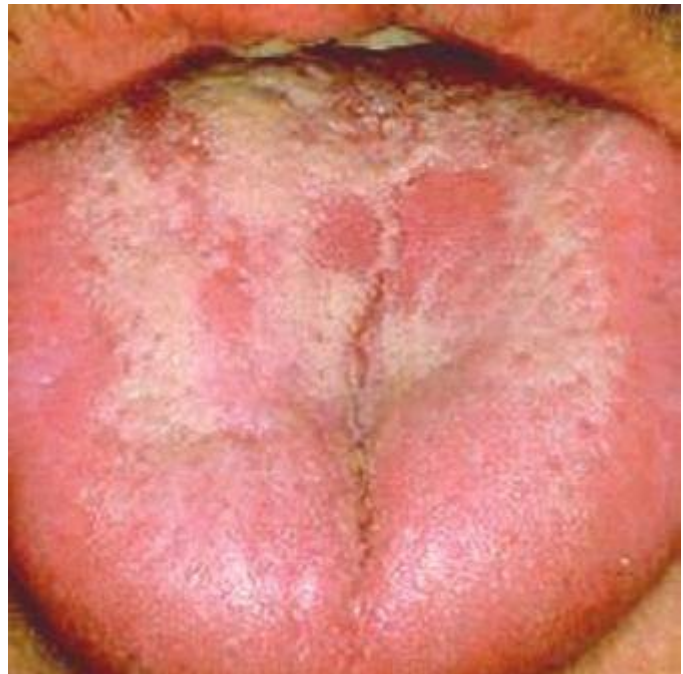

FIGURE 46e-27 White coated tongue—likely candidiasis.



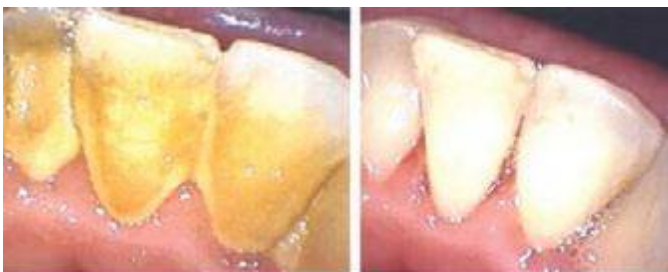

FIGURE 46e-24 A. Calculus. B. Teeth cleaned.

ACKNOWLEDGMENT

Dr. Jane Atkinson was a co-author of this chapter in the 17th edition. Some of the materials have been carried over into this edition.