



FIGURE 46e-16 Gingival recession.



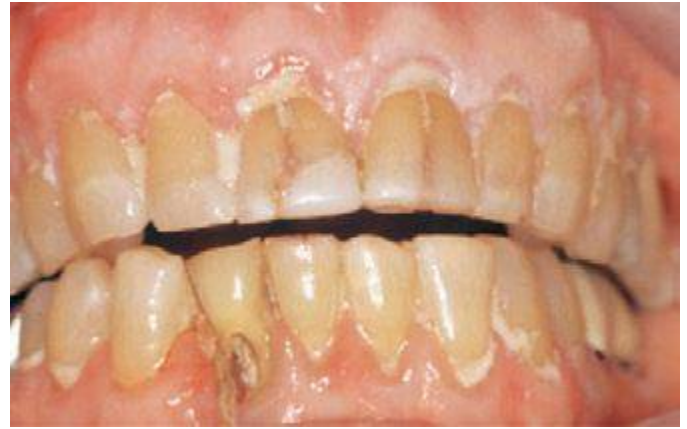

FIGURE 46e-19 Root cavity in presence of severe periodontal disease.



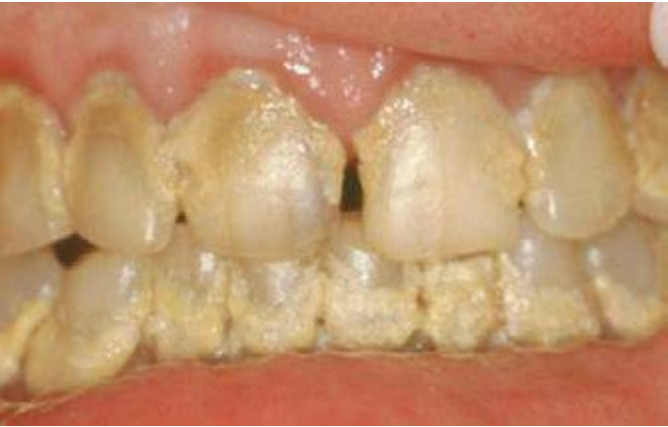

FIGURE 46e-17 Heavy calculus and gingival inflammation.



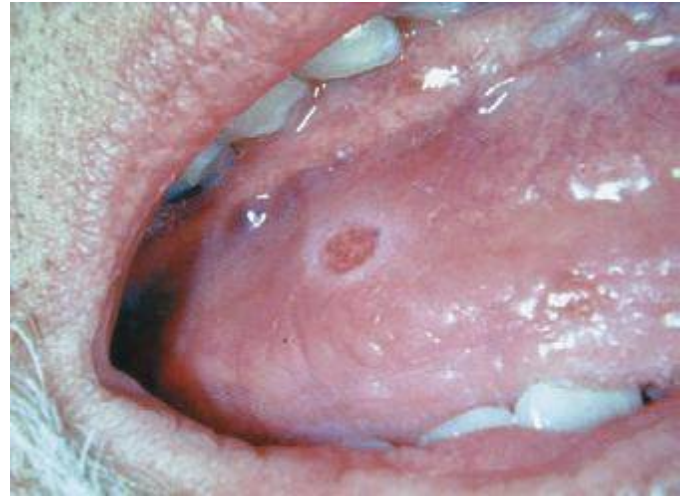

FIGURE 46e-20 Ulcer on lateral border of tongue —potential carcinoma.



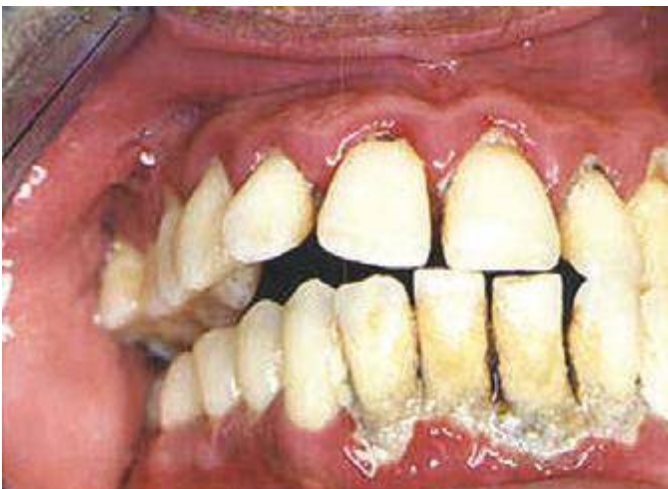

FIGURE 46e-18 Severe gingival inflammation and heavy calculus.



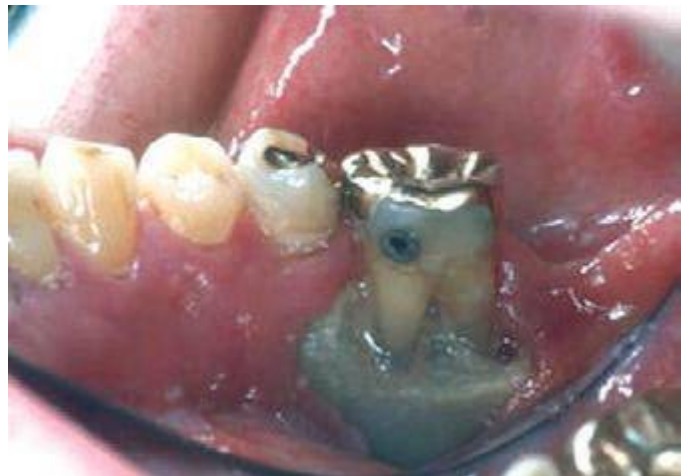

FIGURE 46e-21 Osteonecrosis.