

FIGURE 308e-49 Mycetoma. Fungal ball (*red arrow*) growing in preexisting cavity on the left. Right upper lobe has a large bulla (*black arrow*).

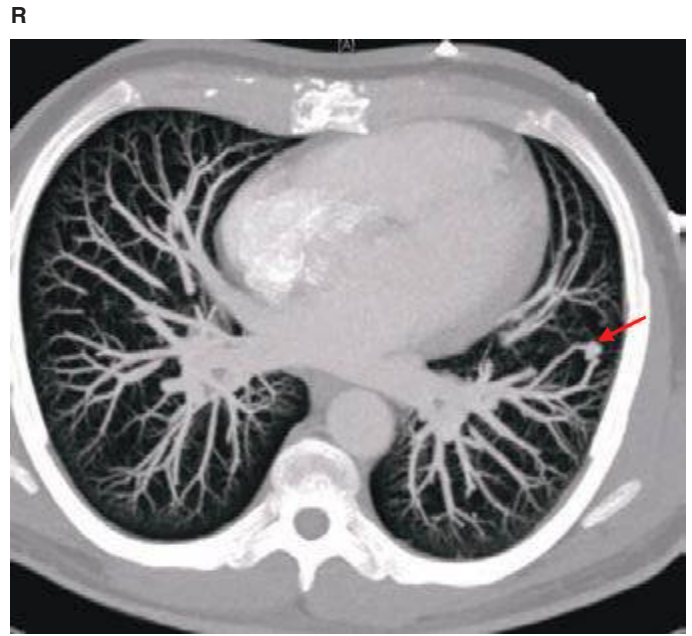

FIGURE 308e-50 Pulmonary arteriovenous malformation (AVM) demonstrated on reformatted CT angiogram (*red arrow*).

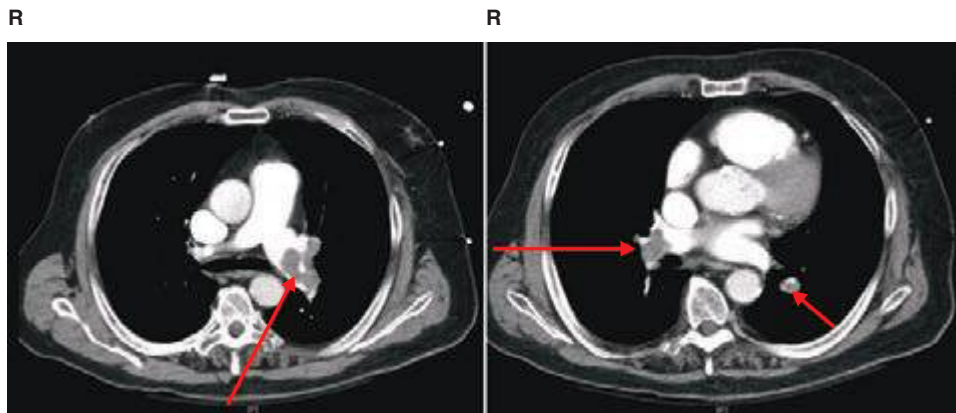

FIGURE 308e-51 Large bilateral pulmonary emboli (intravascular filling defects in contrast scan identified by *red arrows*).