E-FIGURE 56-8 Massive malignant pleural effusion caused by lung cancer.



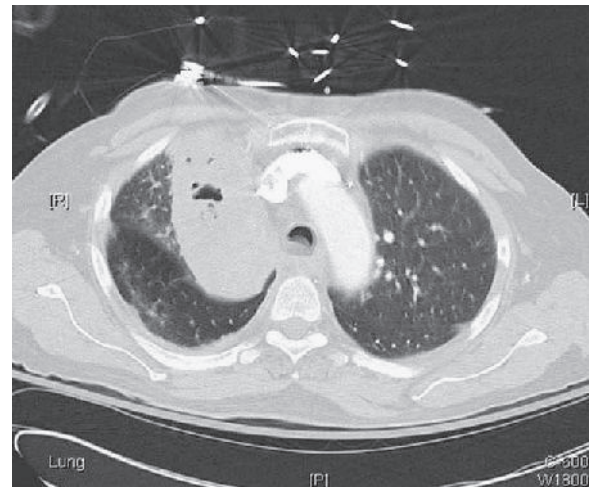

E-FIGURE 56-9 Postobstructive pneumonia.



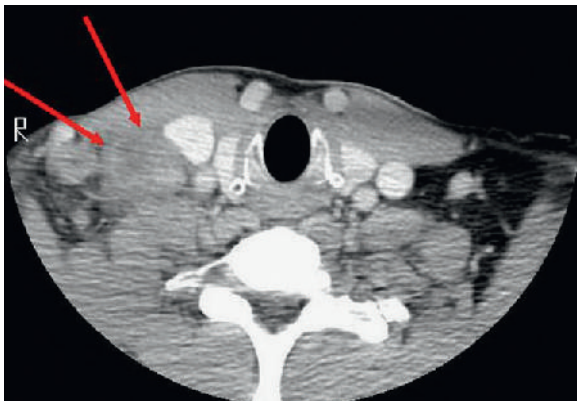

E-FIGURE 56-10 Metastatic lymph node enlargement in the supraclavicular region (*arrows*) caused by lung cancer.



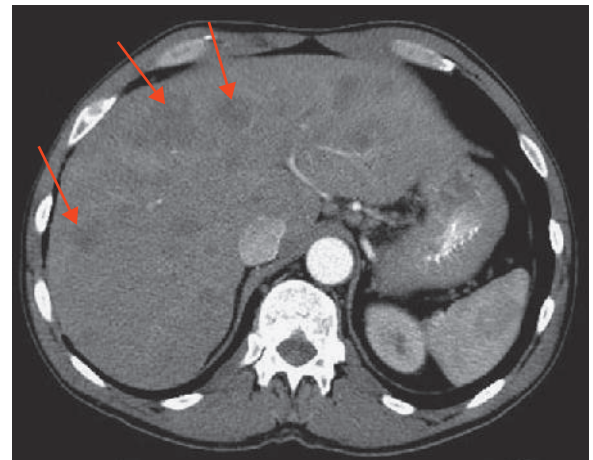

E-FIGURE 56-11 Hepatic metastases (*arrows*) from primary non-small cell carcinoma of the lung (stage IV).



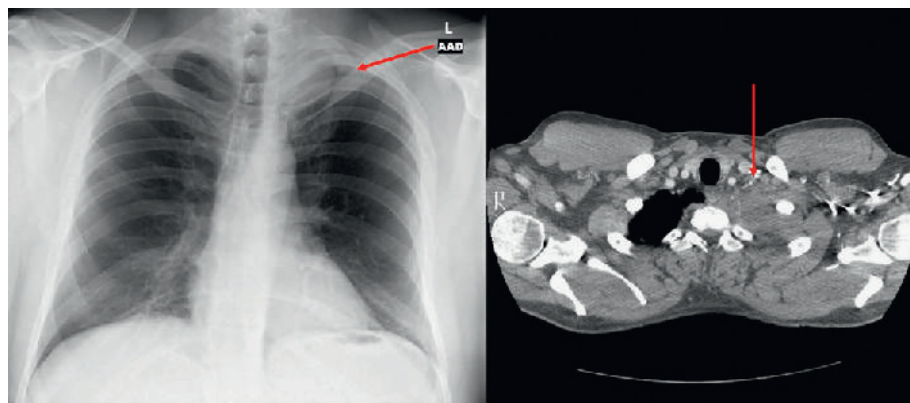

E-FIGURE 56-12 Superior sulcus (Pancoast) tumor of the lung (*arrows*).